Penile/Urethral Structures

Prepuce



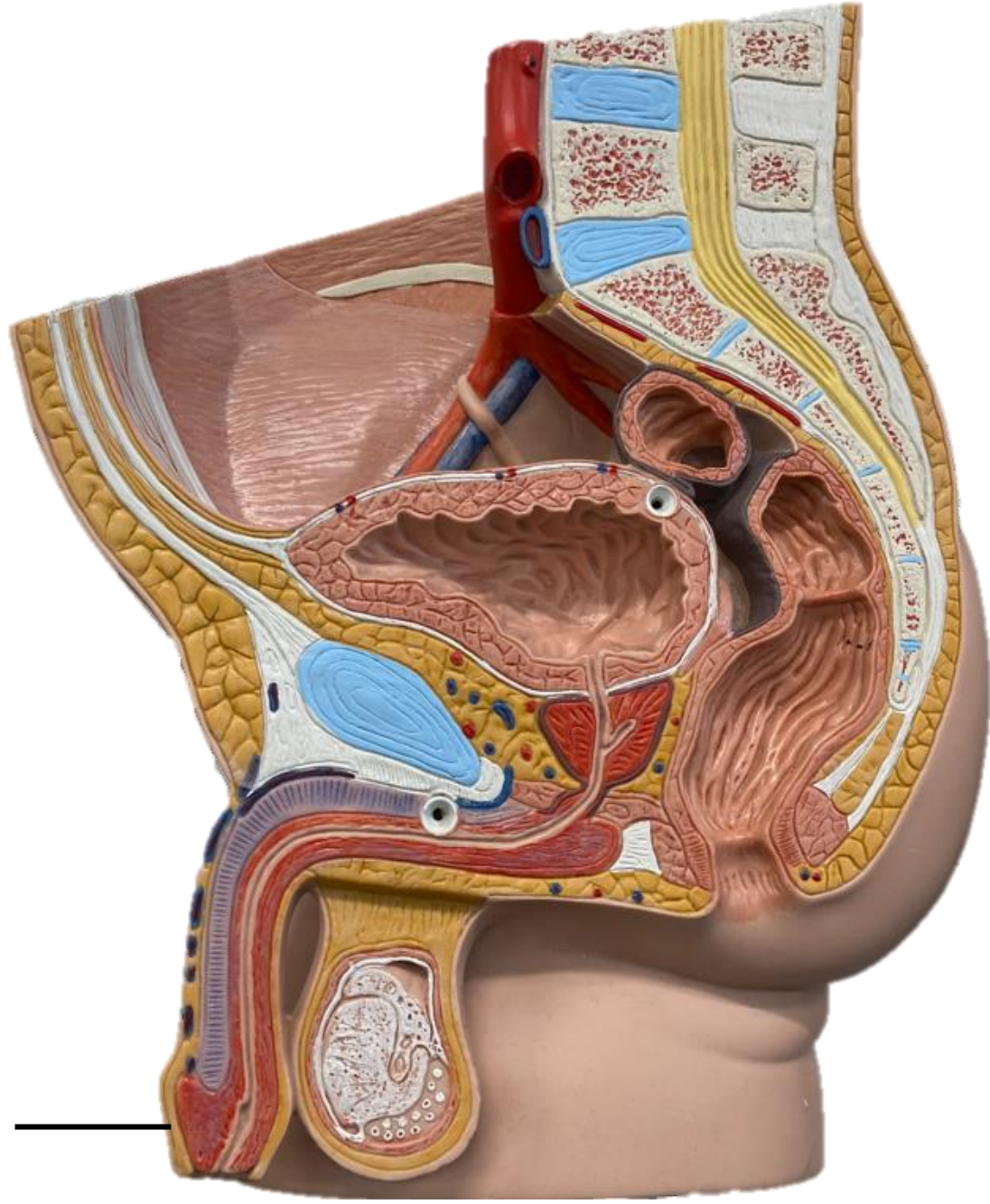

Penile/Urethral Structures



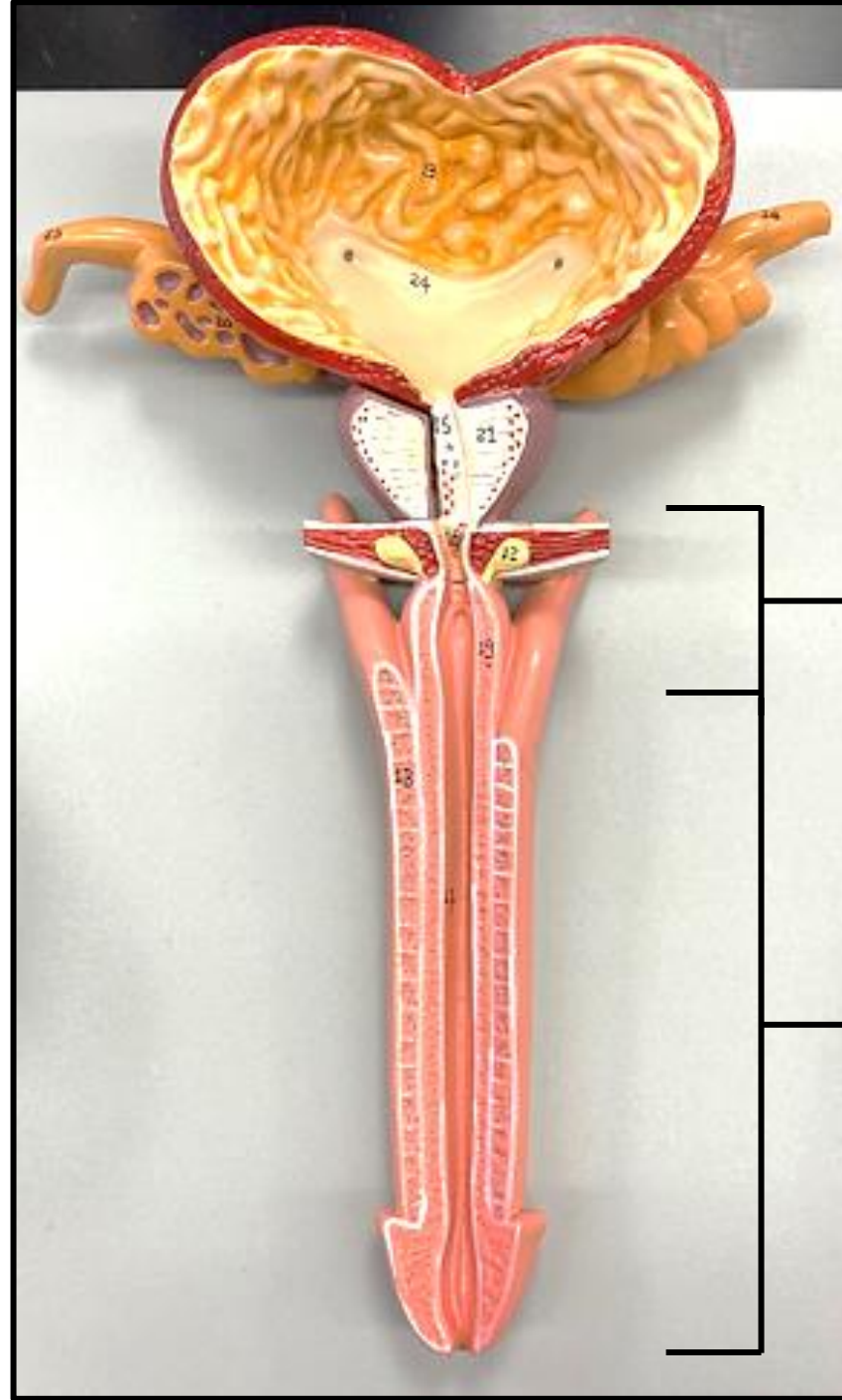

Root of penis

Body of penis

Penile/Urethral Structures



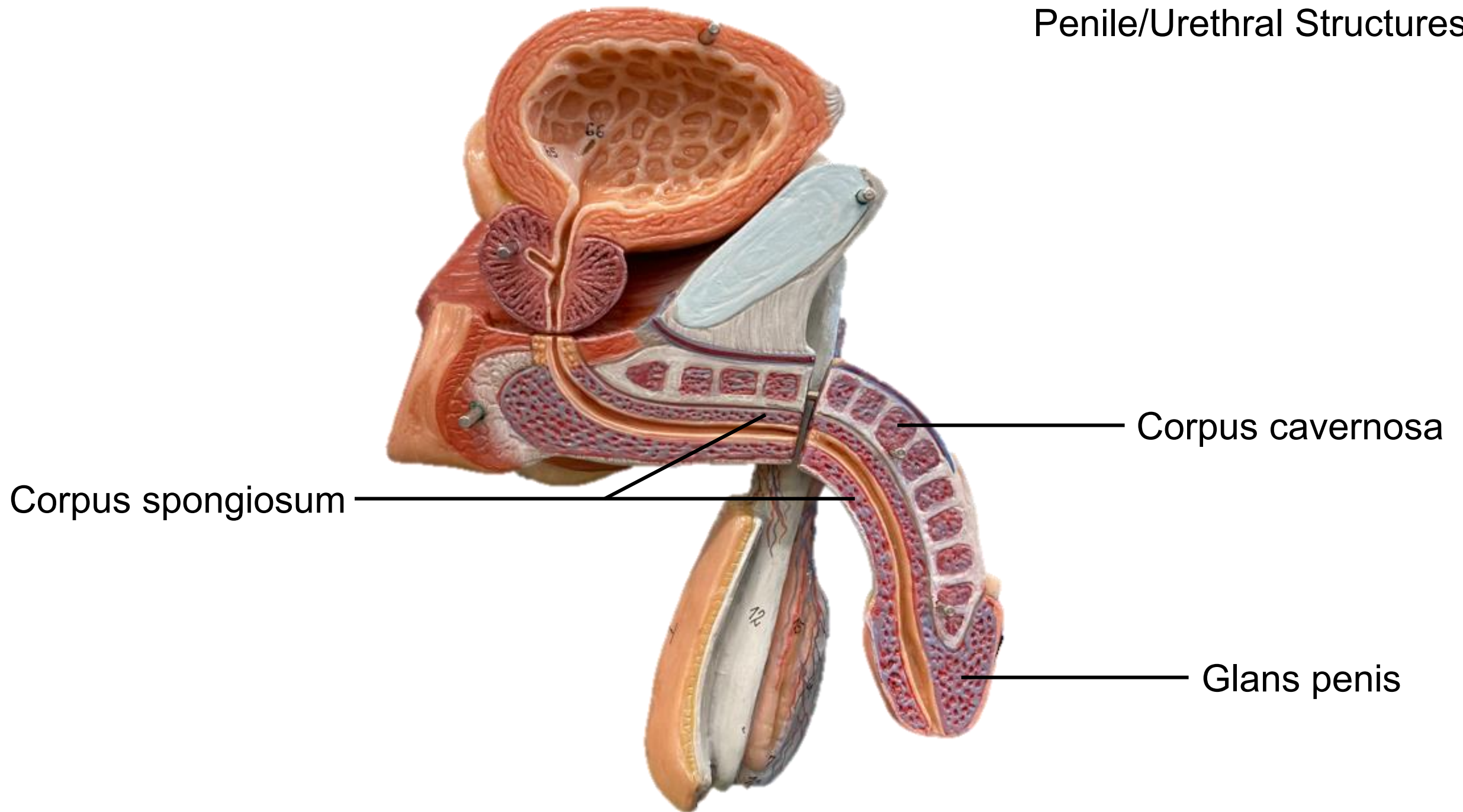

Penile/Urethral Structures



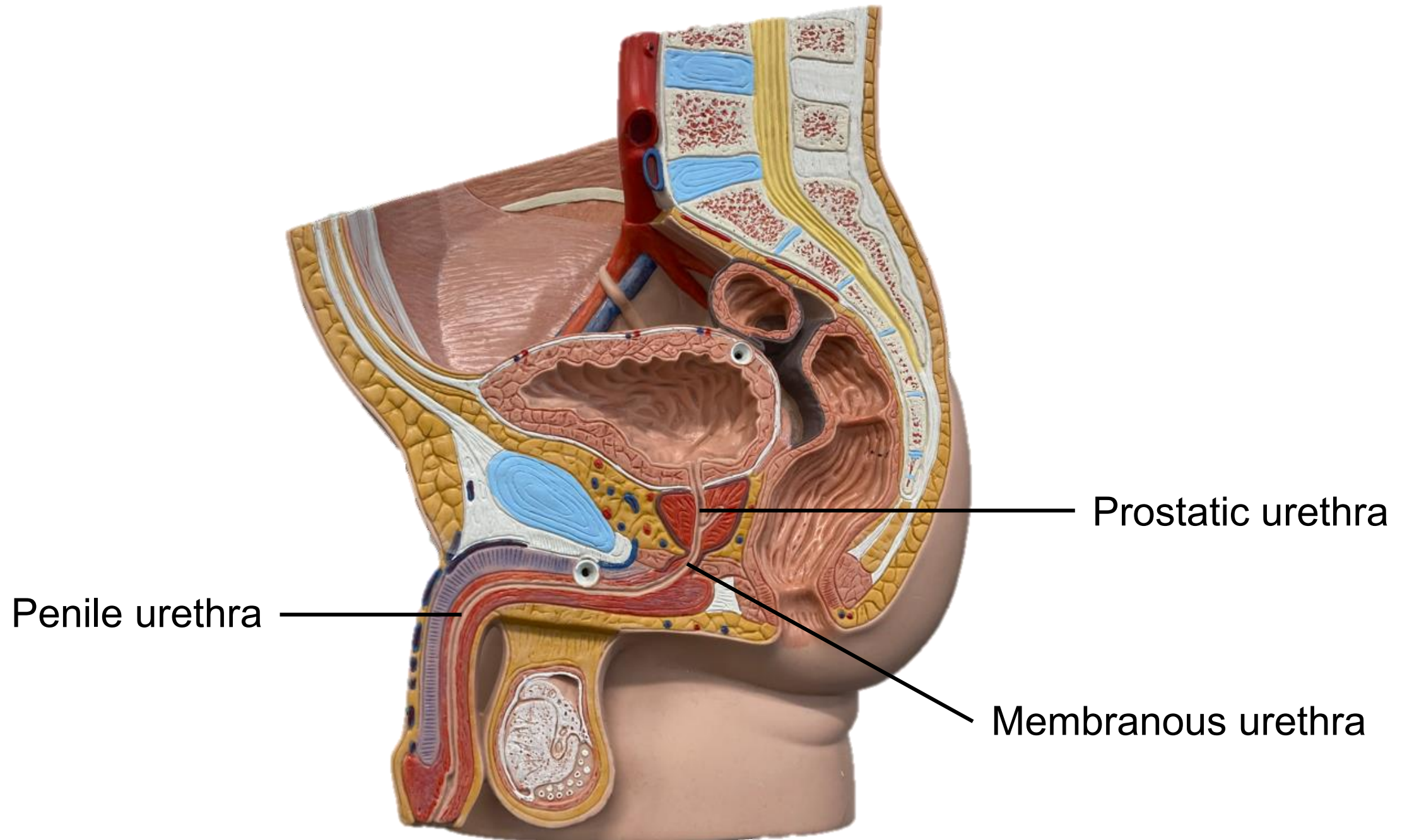

Testes and Associated Structures



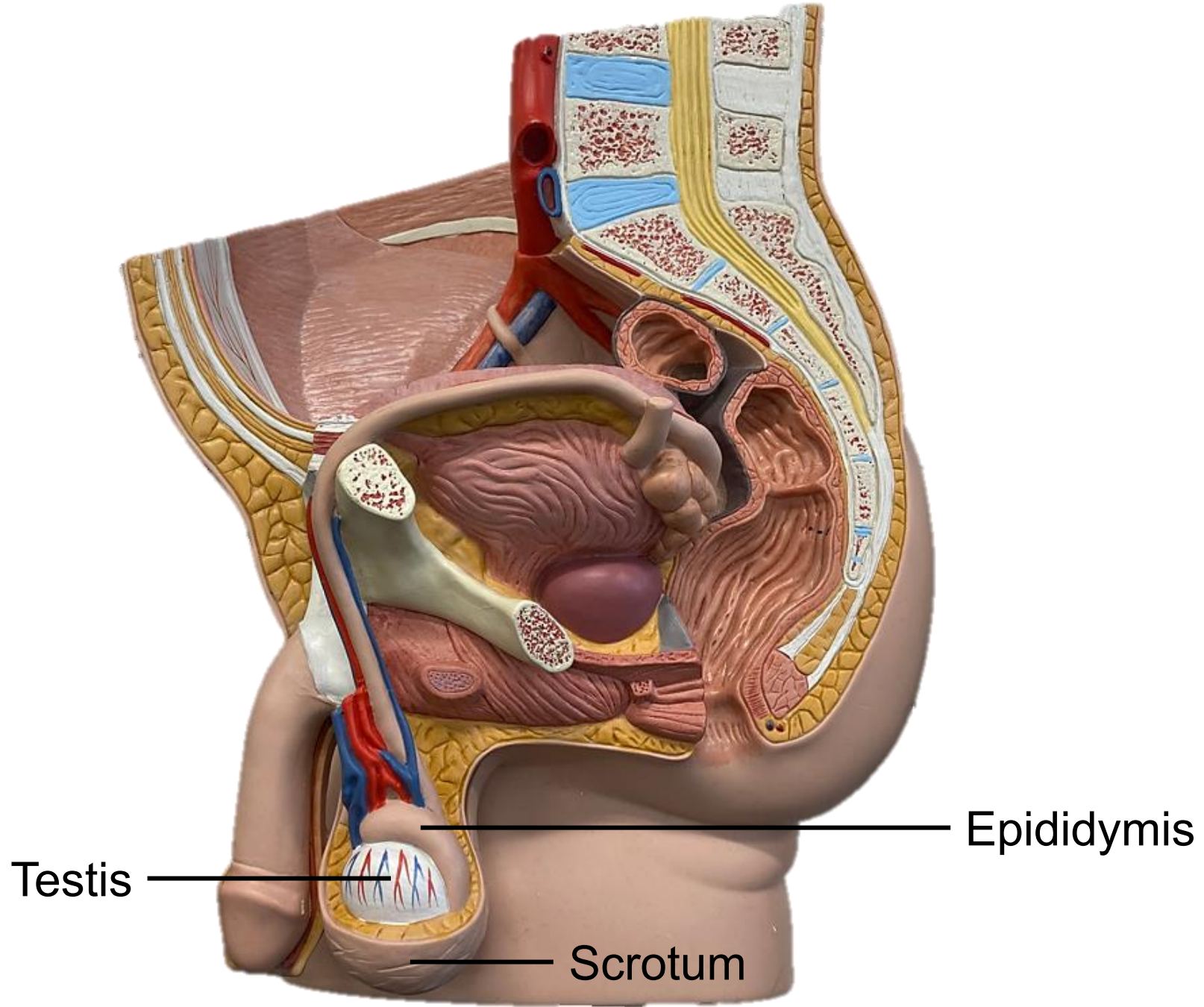

Testes and Associated Structures



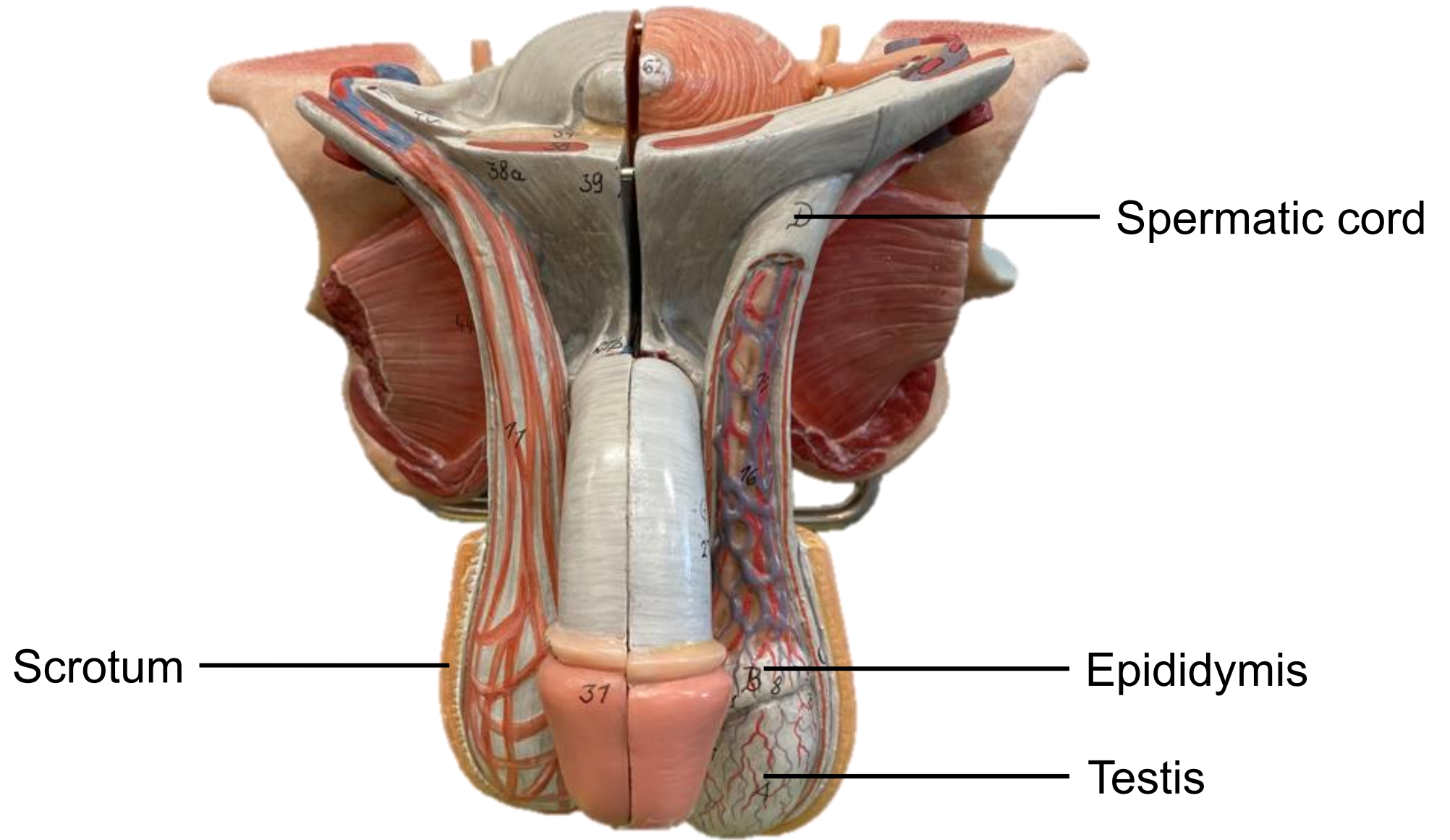

Testes and Associated Structures

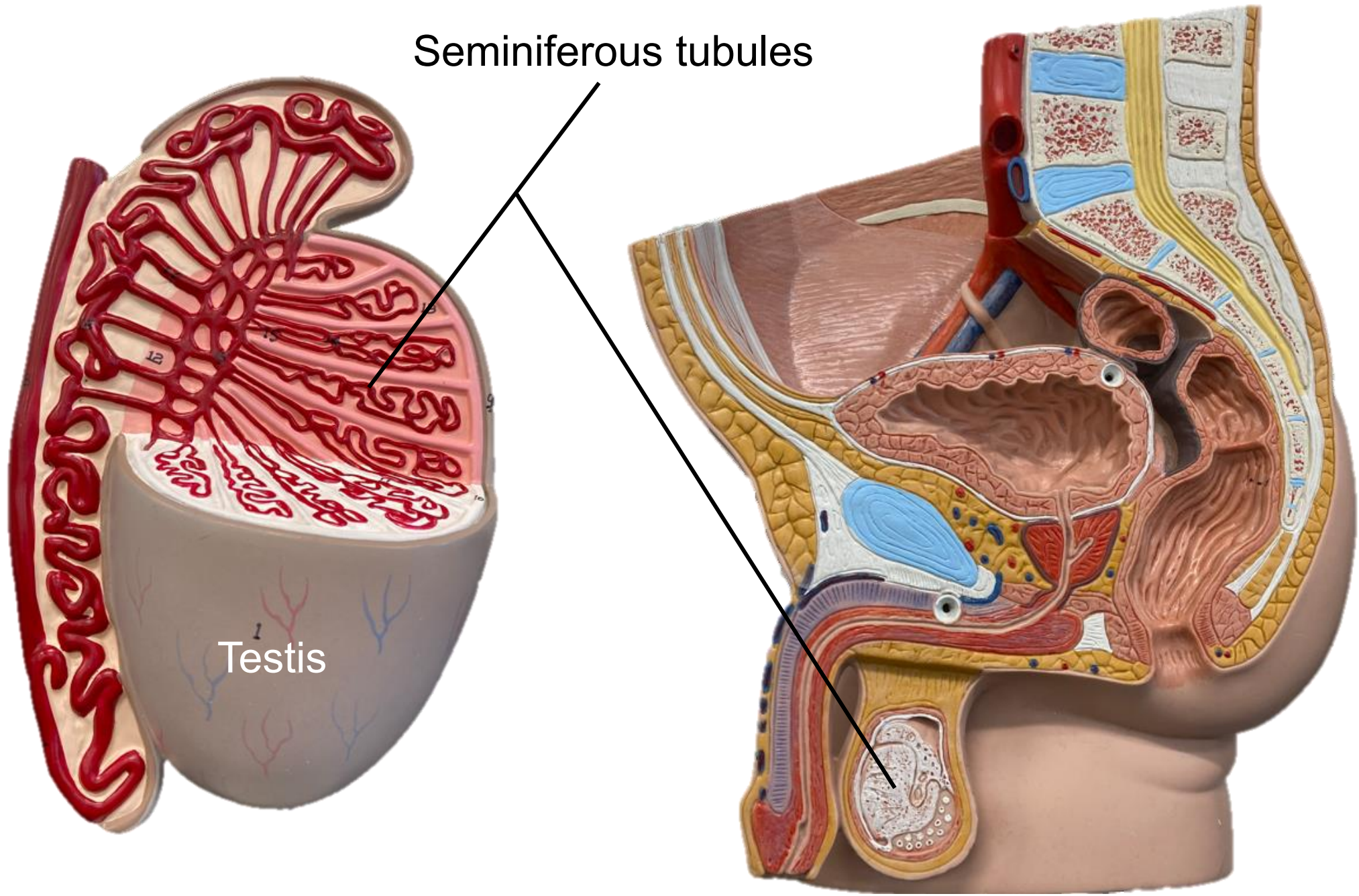

Ducts

Vas deferens

Ampulla of vas
deferens

Common
ejaculatory
duct



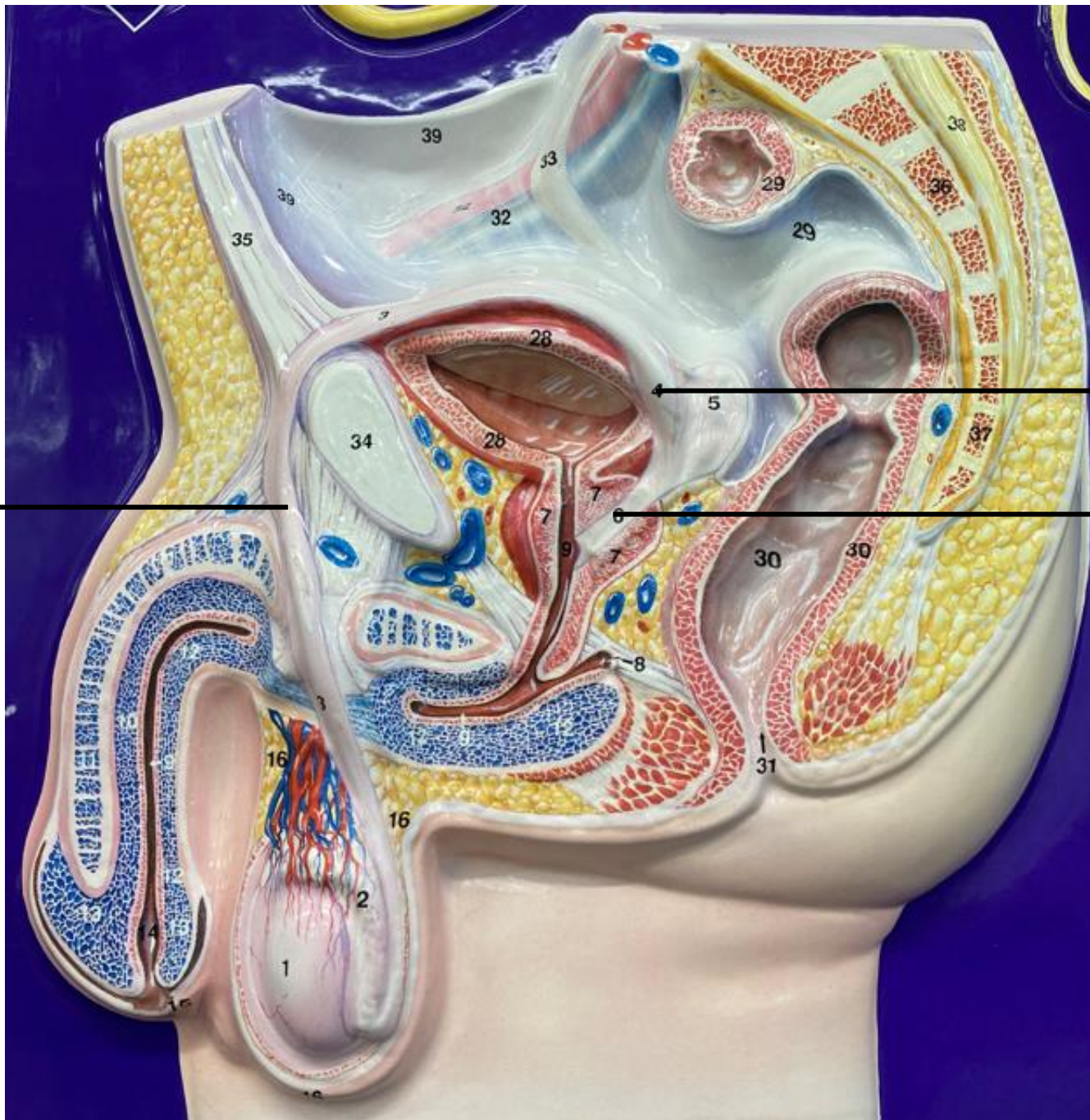

Ducts

Vas deferens



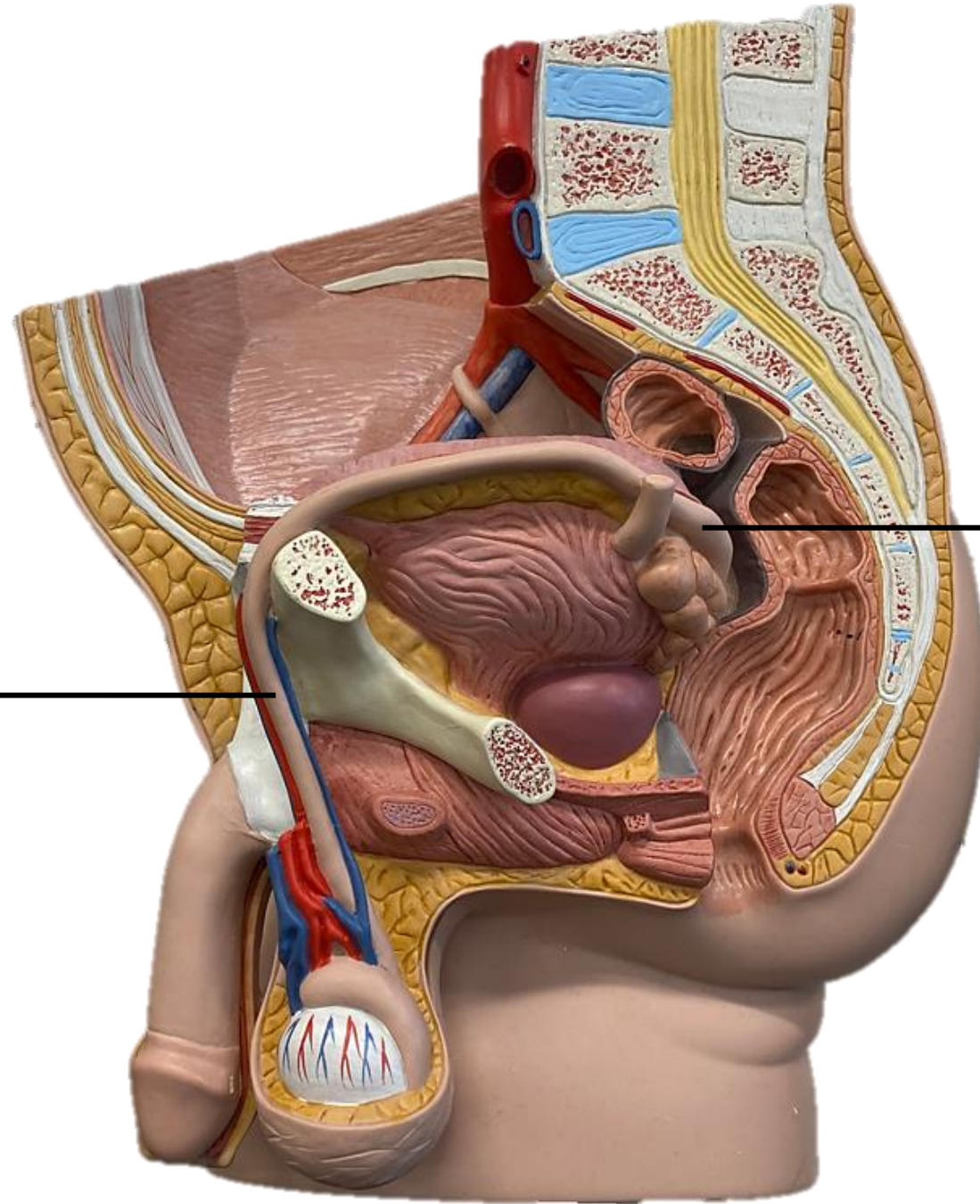

Ampulla of vas
deferens

Ducts

Common
ejaculatory
duct



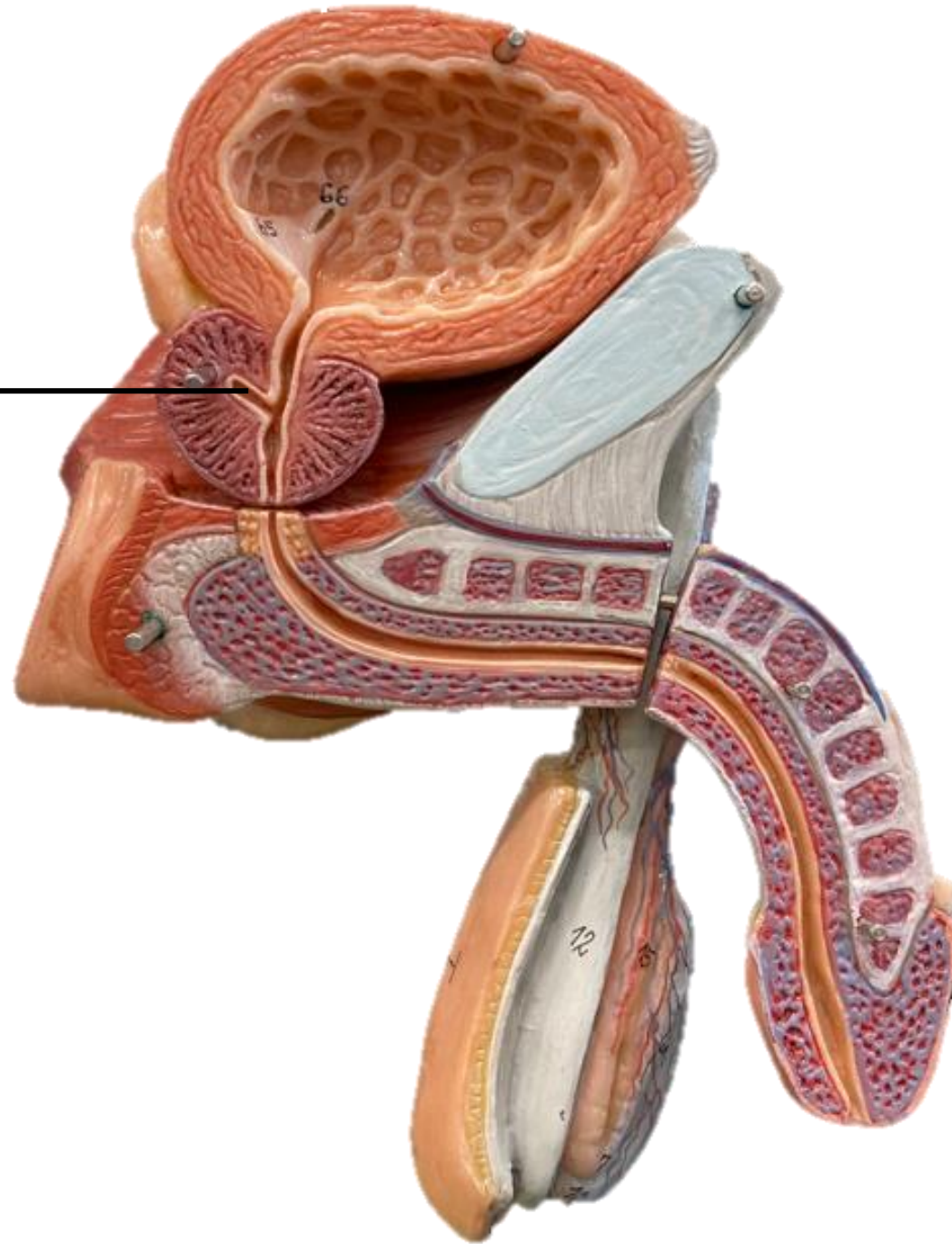

Glands

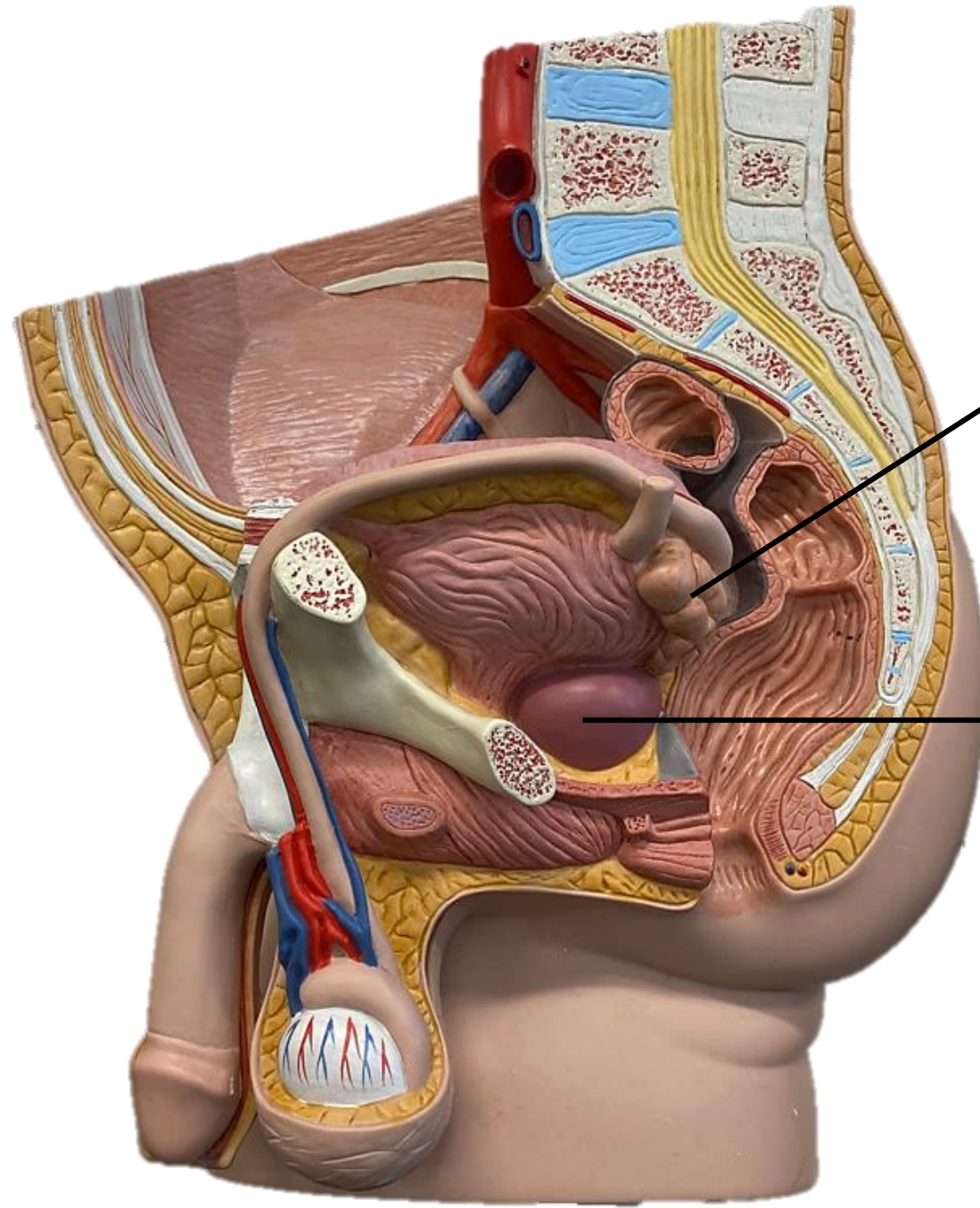

Seminal vesicle

Prostate gland

Glands

Prostate gland



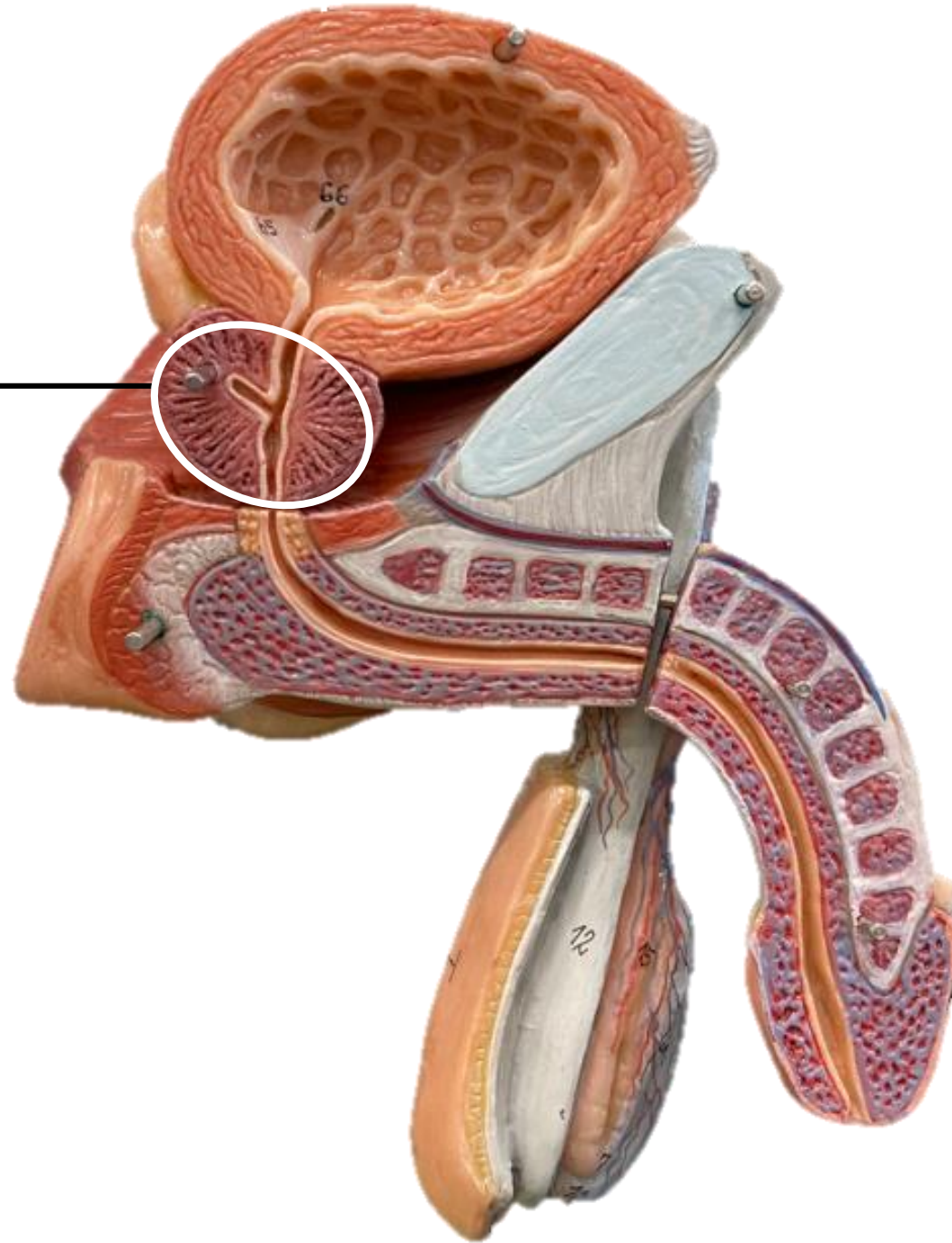

Glands



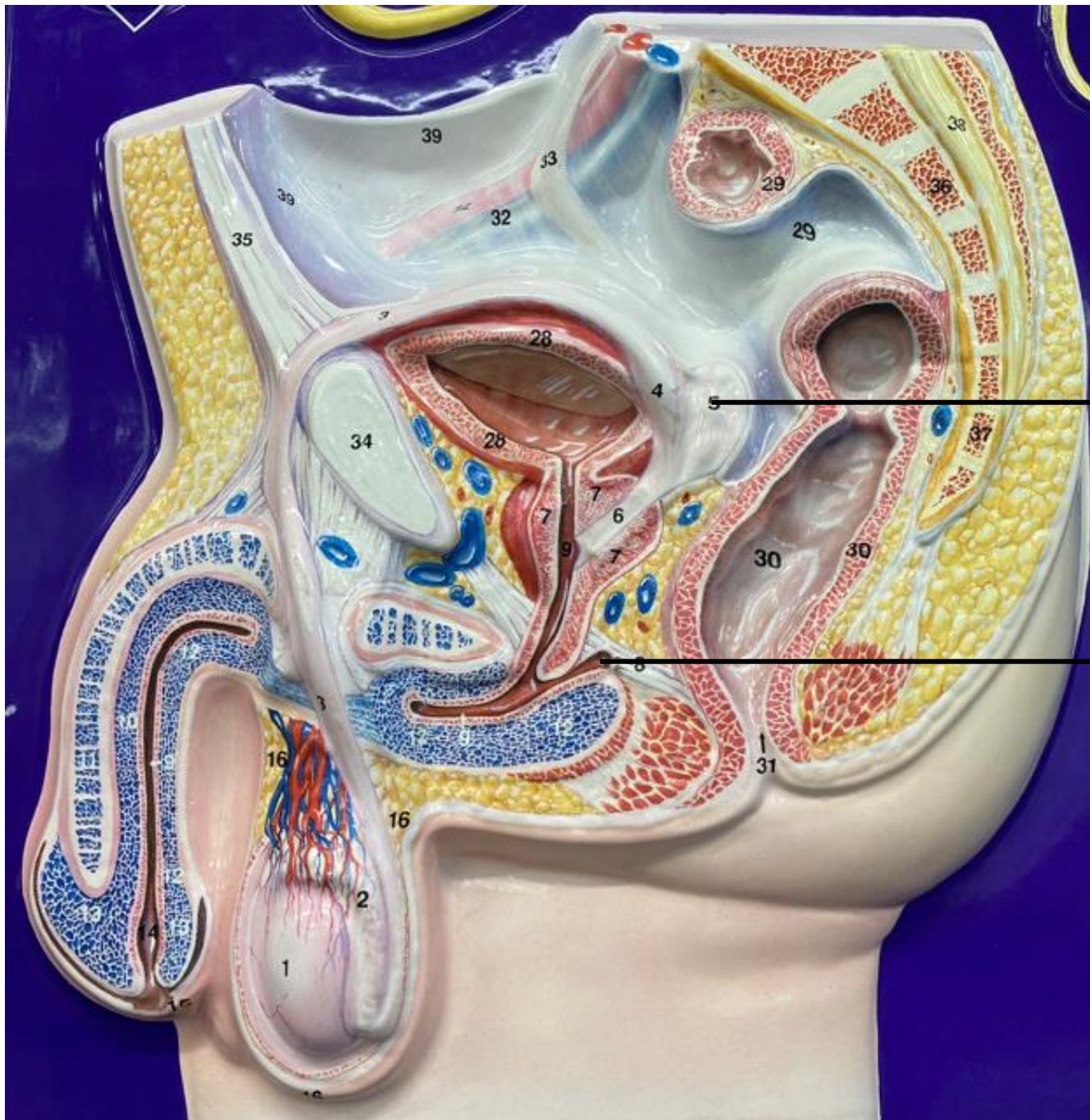

Seminal vesicle

Bulbourethral (Cowper's)
gland

Glands

